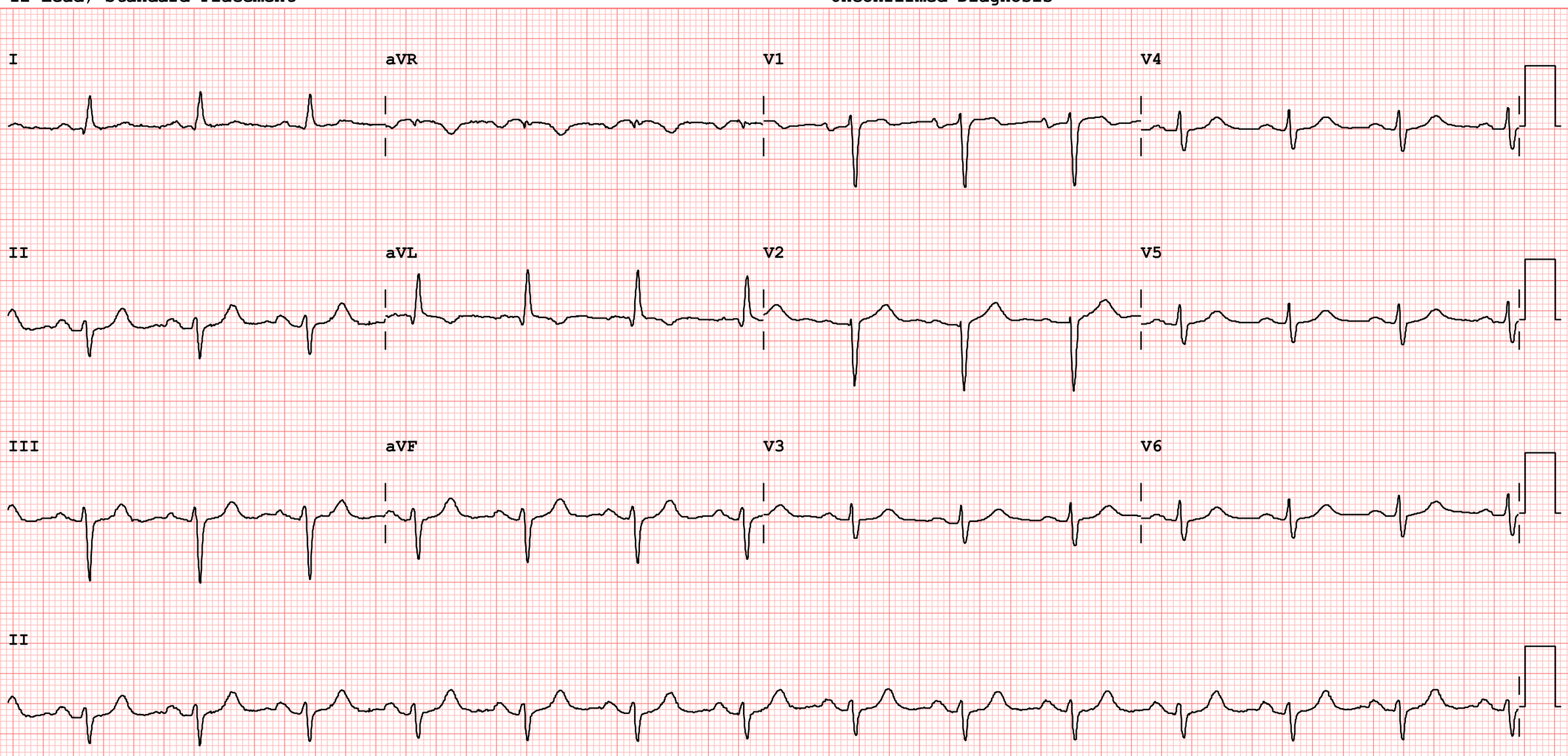
ILAPAKA ILAIAH 06/11/2020 20:05:19

65 Years Male SRINIVASA HEART CENTRE,HNK,WGL.

Rate	83	. SINUS RHYTHM.....normal P axis, V-rate 50- 99
RR	723	. LEFT ANTERIOR FASCICULAR BLOCK.....axis(240,-40), init forces inf
PR	176	. PROBABLE ANTEROSEPTAL INFARCT, OLD.....Q >30mS & abn ST-T, V1-V2
QRSD	94	
QT	370	
QTcB	435	
QTcF	412	
--AXIS--		
P	52	
QRS	-47	
T	74	

- ABNORMAL ECG -

12 Lead; Standard Placement Unconfirmed Diagnosis



Device: Speed: 25 mm/sec Limb: 10 mm/mV Chest: 10.0 mm/mV F 60~ 0.15-150 Hz 100B CL P?